



# Equine Veterinarian Marie Michotte

Orthopedics & Sport medicine

Potaardeberg 55, 9820 Merelbeke - Tel: +32 476 74 86 40

BTW: BE1001120766 - IBAN: BE03001964491284 - BIC: GEBABEBB

## Consultation File

9/04/2026

### Patient

**Nom:** Rothschild Du Fourcroix

**Genre:** Mannelijk

**Race:**

**microchip:** 981100006199730

**Age:** 2 jaar 11 maanden

### Owner

**Nom:**

**Adress:** Rue du Fosteau 137, 6533 Thuin

Bellow you will find details of our consultation:

### Anamnesis

Rothschild presented for radiographic screening.

### Examination

General condition: Good, BCS 4/9, alert

Clinical parameters: Within normal limits

Inspection/palpation: No abnormalities detected

Radiographic examination:

Left forefoot (LF): LM, DPr-PaDiO65°, DLPr-PaMDiO65°, DMPr-PaLDiO65°: No significant radiographic abnormalities

Right forefoot (RF): LM, DPr-PaDiO65°, DLPr-PaMDiO65°, DMPr-PaLDiO65°: No significant radiographic abnormalities

Left fore fetlock (LF): LM, DP: No significant radiographic abnormalities

Right fore fetlock (RF): LM, DP: No significant radiographic abnormalities

Left hind fetlock (LH): LM, DPI: Small depression in the sagittal ridge of MT III; no other significant radiographic abnormalities

Right hind fetlock (RH): LM, DPI: Small depression in the sagittal ridge of MT III; no other significant radiographic abnormalities

Left hock (LH): LM, DL-PIMO, DM-PILO: No significant radiographic abnormalities

Right hock (RH): LM, DL-PIMO, DM-PILO: Radiolucent opacity on the lateral trochlea of the tibia; no other significant radiographic abnormalities

Left stifle (LH): LM, Cd-Cr: No significant radiographic abnormalities

Right stifle (RH): LM, Cd-Cr: No significant radiographic abnormalities

Thoracolumbar spine: LL: No significant radiographic abnormalities

Ultrasonographic examination:

Right hock (RH): Presence of a hyperechoic structure at the level of the lateral trochlea of the tibia. No evidence of fragmentation and no other abnormalities detected.

### Diagnosis

Presence of a hyperechoic structure at the level of the lateral trochlea of the tibia



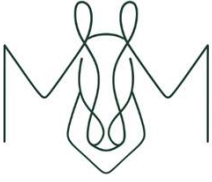

# Equine Veterinarian Marie Michotte

Orthopedics & Sport medicine

Potaardeberg 55, 9820 Merelbeke - Tel: +32 476 74 86 40

BTW: BE1001120766 - IBAN: BE03001964491284 - BIC: GEBABEBB

---

## **Traitment**

Non-aplicable

## **Follow up**

Non-aplicable.

Do not hesitate to contact us if you have any questions.

Kind regards,

**DVM Marie Michotte**

Orthopedics & Sportmedicine

+32 476 74 86 40

[info@equinevetmichotte.be](mailto:info@equinevetmichotte.be)